A Clinicopathological Study of Emergency Appendectomy

Mohammed Zourob, Jordanian Board, MRCS* Suhail Baithun, MBCHB, FRCPath** Francis O Cunningham, BChBAO, FRCSI*** Mirza Faraz Saeed, FICS, MS**** Martin T Corbally, FRCS, MRCPI**** Mina Girgis, MBBCh, MRCS**** Mohamed Al Hamar, MD****** Khalid Al-Sindi, MIAC, FRCPath******

Background: Acute appendicitis is one of the most frequent reasons for admission to the surgical unit and appendectomy is the most common emergency procedure performed worldwide. The accuracy of diagnosis is not straightforward at all times. A lower negative appendectomy rate (NAR) is regarded internationally as a quality indicator of the treating center.

Objective: To determine the diagnostic accuracy of appendicitis by clinical, radiological and histopathological findings.

Design: A Retrospective Review.

Setting: King Hamad University Hospital, Bahrain.

Method: Patients who had appendectomy were included in the study. Data were documented between January 2013 and December 2014. All patients above 14 years of age were included. Incidental appendectomy and appendicitis during pregnancy were excluded from the study.

Result: The medical records of 286 patients who underwent appendectomy were reviewed; 187 (65.4%) were males. The mean age was 29.3 years. The negative appendectomy rate (appendix is normal on histopathology) was 29 (10.1 %) while another pathology other than appendicitis was found in one (0.349%). Twenty-nine patients had a normal appendix, 20 were females. The total perforation rate was 28 (10%). Complications were encountered in 2 (0.69%) patients. Ultrasound was used in 86 (30.1%) patients and conventional tomography used in 67 (23.43%) cases. The overall accuracy of both clinical and radiological diagnosis was 89.16%. The mean age was 29.3 years.

Conclusion: The diagnostic accuracy, in our study, was 89.16%. Clinical diagnosis and radiological imaging, especially in females, could decrease the NAR to an acceptable rate.

Bahrain Med Bull 2016; 38(4): 219 - 222

Acute appendicitis is possibly the most frequent reason for admission to any surgical unit worldwide. Approximately 5% to 8% of the population in Western countries would have appendicitis sometime during their life, with a peak incidence between 10 and 30 years of age¹. The clinical presentation of periumbilical pain radiating to the right lower quadrant followed by anorexia and tenderness are unfortunately not a constant feature of acute appendicitis and usually present only in 37% to 53% of patients. The symptoms could be the initial

complaint of other pathologies which mimic appendicitis, especially among females². Atypical histories lack this typical progression and may include pain in the right-lower quadrant as an initial symptom, which could lead to a delayed diagnosis or even a missed diagnosis³.

Ultrasound (US) and CT scan have been widely used as an adjunct to the clinical examination in atypical and complicated cases, especially in females⁴. The use of US is undermined by

*	Senior Registrar
	Department of General Surgery
**	Consultant
	Department of Pathology
	King Hamad University Hospital
***	Professor of Clinical Surgery
	The Royal College of Surgeons in Ireland, Medical University Bahrain
****	Registrar
	Department of General Surgery
****	Chief of Medical Staff, Consultant Pediatric Surgeon
	Department of Surgery
	Professor and Head of Surgery Department, RCSI-MUB
*****	Senior House Officer
	Department of Pathology
******	Chief of Pathology, Blood Bank and Laboratory Medicine
	Consultant and Associate Professor of Pathology
	Director of Diagnostic Departments, Rehabilitation and Allied Health Services
	King Hamad University Hospital
	Kingdom of Bahrain
	E-mail: mohammed.zurub@khuh.org.bh

user experience, and more accurate results are produced by using CT with a sensitivity of 83.7% and a specificity of 95.9%⁵.

The increased use of CT has significantly decreased the NAR, especially in females younger than 45 years of age⁶⁻⁸. Histopathology of the appendectomy specimen is routinely performed in our institution for correlation with the clinical diagnosis.

The aim of this study is to determine the diagnostic accuracy of appendicitis by clinical, radiological and histopathological findings.

METHOD

Data of patients who underwent appendectomy was reviewed from January 2013 to December 2014. The diagnosis was correlated with the histopathology report, which was revised independently by two pathologists.

Cases of lymphoid hyperplasia and fibrous obliteration of the lumen of the appendix without evidence of inflammation were not considered as appendicitis in our study⁹. The variables in the data were analyzed using IBM SPSS version 23.

RESULT

Two hundred eighty-six patients had appendectomy between 1 January 2013 and 31 December 2014. The mean age of the patients was 29.3 years; 187 (65.4%) were males and the male to female ratio was 2:1. Table 1 summarizes the patients' characteristics and the radiological results of both the US and CT scans. The histopathological findings of the patients are described in detail in table 2 and figure 1. An abdominal US scan was used in 86 (30.0%) patients and of these, 69 (80.2%) were females; in 28 (32.5%), the appendix was not visualized; 42 (48.8%) patients were histologically proven appendicitis. The number of false positive US results were 2 (2.3%) and false negative was 9 (10.5%).

CT scan was used in 67 (23.42%) patients; 28 were females. The CT identified 63 out of 67 patients (94%) and one out of 67 (1.5%) patient was false negative (chronic appendicitis in the final histopathology result). In one out of the 67 (1.5%) patients, the appendix could not be visualized. Combined abdominal US and CT scanning were used in 12 (4.2%) patients.

	Table 1: Patient	s' Characteristics,	US and	CT Scan
--	-------------------------	---------------------	--------	----------------

	14-18	26 (9%)		
	18-29	133 (46.5%)		
Age	30-49	118 (41.3)		
0	≥50	9 (3.1%)		
	Total Patients	286 (100%)		
	Male	187 (65.4%)		
Sex	Female	99 (34.6%)		
	Total Patients	286 (100%)		
	Male	9 (31.03%)		
NAR	Female	20 (71.4%)		
	Total NAR	29 (10.9%)		
Total Ultrasounds Done		86 (30%)		
	US Positive	42 (61.7%)		
Total CT Done		67 (23.4%)		
	CT Positive	56 (96.5%)		
Clinical Diagnosis A	134 (47.5%)			

Table 2: Histopathology Findings

	Number	Percentage
Acute Appendicitis	228	79.72%
Acute Appendicitis with Perforation	28	9.79%
Normal Appendix	29	10.13%
Carcinoid Tumor	1	0.35%
Total	286	100%

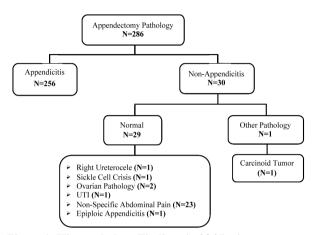

Figure 1: Histopathology Findings in 286 Patients

The sensitivity of CT scan in our study was approximately 98.2%, positive predictive value (PPV) was 91.8%, and the overall accuracy was 90.3%, see table 3.

Table 3: Diagnostic Accuracy Measures of US, CT Scan and WBC Count

	Ultrasound	CT Scan	WBC Count >10,000
Sensitivity	82.3 %	98.2%	76.8%
Specificity	33.3%	*	48.1%
Positive Predictive Value (PPV)	95.4%	91.8 %	93.2%
Negative Predictive Value (NPV)	10.0%	*	18.3%
Overall Accuracy	79.6 %	90.3 %	74.1%

* Specificity and NPV could not be calculated for CT because none of the histologically normal cases were identified as normal by the CT.

Specificity and negative predictive values (NPV) could not be calculated because none of the true negatives (identified by histopathology) were identified as negative by the CT.

WBC count value of greater than 10,000 cells/uL was considered significant. Two hundred eleven (73.8%) patients with positive pathology of acute appendicitis had WBC of greater than 10,000. However, WBC alone is not a specific marker of acute appendicitis and is commonly increased in patients with other inflammatory conditions. Table 3 summarizes the diagnostic accuracy measures of both the US and CT scans and descriptive statistics of the WBC counts.

The most frequent abdominal sign of acute appendicitis was right-iliac fossa tenderness, which was positive in 280 (97.9%)

patients. Rebound tenderness occurred in 196 (68.5%) patients, guarding occurred in 76 (26.6%) patients and rigidity of a palpable mass in 3 (1%) patients.

Acute appendicitis was diagnosed in 256 (89.5%) cases. Of the 30 remaining, one (0.3%) patient had carcinoid tumor; the remaining 29 (10.1%) cases showed relatively normal appendix including the presence of luminal fecalith and lymphoid follicular hyperplasia, but no unequivocal early or transmural acute inflammation was present.

The perforations were seen in 28 (10%) patients. Complications were seen in 2 (0.69%) patients; the intra-abdominal collection was managed by US-guided aspiration and postoperative fever of unknown cause managed conservatively with intravenous antibiotics.

DISCUSSION

Despite appendicitis being the most common emergency surgical condition, diagnosis by clinical means alone remains challenging, even for senior consultants. Missed appendicitis is one of the most common reasons for litigation against emergency department physicians in the United States; up to one-third of the claims are successful⁸.

The classical presentation of periumbilical pain localized later to the RIF followed by anorexia is only present in 37% to 53% of patients². The accuracy of diagnosing acute appendicitis on clinical grounds ranges from 70% to 87%^{10,11}. In our study, we relied largely on the history and physical examination together with laboratory investigations and radiological examinations. The clinical diagnosis accuracy without radiological imaging was 136 (47.6%) cases.

A high rate of NAR was formerly acceptable to avoid complications, especially perforation and abscess formation⁹. A higher NAR has been reported among females¹². Several studies now report a gradual decline of NAR due to increased use of advanced radiological tools and, accordingly, the previously reported 15% to 25% NAR is not acceptable¹³. The currently acceptable NAR is less than 10%⁸. In our study, NAR was 9.4%.

Several studies have found an increased risk of cancer associated with exposure to radiation mainly as a result of abdominal and pelvic scan^{14,15}. Low-dose radiation CT has been used as an alternative to the standard one as it delivers only 25% of radiation with no difference in NAR and/or the accuracy of perforation rate¹⁶⁻¹⁸.

Although US is a useful aid in diagnosing appendicitis, it is not without limitations^{19,20}. US is largely operator dependent and certain body habitus might compromise the study, such as fatty body habitus and/or massively dilated bowel loops. Another important limitation is the sensitivity and specificity of perforated appendicitis is lower in non-perforated appendicitis²¹. Macroscopically normal appendix does not exclude the diagnosis of microscopic appendicitis²².

CONCLUSION

Diagnosis of appendicitis remains largely clinical. Radiological means, especially CT scans have an important role in questionable diagnosis, notably in females. Every effort should be made to decrease NAR with judicial use of radiological investigations. Low-dose radiation CT scan could be an alternative to the standard CT scan with contrast material to decrease the exposure to high radiation.

In our experience, the accuracy of diagnosing appendicitis lies within the internationally accepted reports of NAR of 10.1%. The perforation rate is also within the accepted international rates.

Author Contribution: All authors share equal effort contribution towards (1) substantial contribution to conception and design, acquisition, analysis and interpretation of data; (2) drafting the article and revising it critically for important intellectual content; and (3) final approval of manuscript version to be published. Yes.

Potential Conflicts of Interest: None.

Competing Interest: None.

Sponsorship: None.

Acceptance Date: 20 September 2016.

Ethical Approval: Approved by the Research and Ethics Committee, King Hamad University Hospital, Bahrain.

REFERENCES

- Townsend CM, Beauchamp RD, Evers BM, et al, Eds. Sabiston Textbook of Surgery: The Biological Basis of Modern Surgical Practice. 19th Ed. United States: Saunders, 2012: 1279-91.
- Wagner JM, McKinney WP, Carpenter JL. Does This Patient Have Appendicitis? JAMA 1996; 276(19):1589-94.
- 3. Doherty GM. Current Diagnosis and Treatment. New York: McGraw-Hill, 2010: 615-20.
- de Castro SM, Ünlü C, Steller EP, et al. Evaluation of the Appendicitis Inflammatory Response Score for Patients with Acute Appendicitis. World J Surg 2012; 36(7):1540-5.
- Al-Khayal KA, Al-Omran MA. Computed Tomography and Ultrasonography in the Diagnosis of Equivocal Acute Appendicitis. A Meta-Analysis. Saudi Med J 2007; 28(2):173-80.
- Seetahal SA, Bolorunduro OB, Sookdeo TC, et al. Negative Appendectomy: A 10-Year Review of a Nationally Representative Sample. Am J Surg 2011; 201(4):433-7.
- Coursey CA, Nelson RC, Patel MB, et al. Making the Diagnosis of Acute Appendicitis: Do More Preoperative CT Scans Mean Fewer Negative Appendectomies? A 10-Year Study. Radiology 2010; 254(2):460-8.
- 8. Drake FT, Flum DR. Improvement in the Diagnosis of Appendicitis. Adv Surg 2013; 47:299-328.

- 9. Webb EM, Nguyen A, Wang ZJ, et al. The Negative Appendectomy Rate: Who Benefits from Preoperative CT? AJR Am J Roentgenol 2011; 197(4):861-6.
- 10. Andersson RE. Meta-Analysis of the Clinical and Laboratory Diagnosis of Appendicitis. Br J Surg 2004; 91(1):28-37.
- Unlü C, de Castro SM, Tuynman JB, et al. Evaluating Routine Diagnostic Imaging in Acute Appendicitis. Int J Surg 2009; 7(5):451-5.
- Charfi S, Sellami A, Affes A, et al. Histopathological Findings in Appendectomy Specimens: A Study of 24,697 Cases. Int J Colorectal Dis 2014; 29(8):1009-12.
- Seetahal SA, Bolorunduro OB, Sookdeo TC, et al. Negative Appendectomy: A 10-Year Review of a Nationally Representative Sample. Am J Surg 2011; 201(4):433-7.
- Berrington de González A, Mahesh M, Kim KP, et al. Projected Cancer Risks from Computed Tomographic Scans Performed in the United States in 2007. Arch Intern Med 2009; 169(22):2071-7.
- 15. Smith-Bindman R, Lipson J, Marcus R, et al. Radiation Dose Associated with Common Computed Tomography Examinations and the Associated Lifetime Attributable Risk of Cancer. Arch Intern Med 2009; 169(22):2078-86.
- Kim K, Kim YH, Kim SY, et al. Low-Dose Abdominal CT for Evaluating Suspected Appendicitis. N Engl J Med 2012; 366(17):1596-605.

- Keyzer C, Tack D, de Maertelaer V, et al. Acute Appendicitis: Comparison of Low-Dose and Standard-Dose Unenhanced Multi-Detector Row CT. Radiology 2004; 232(1):164-72.
- Seo H, Lee KH, Kim HJ, et al. Diagnosis of Acute Appendicitis with Sliding Slab Ray-Sum Interpretation of Low-Dose Unenhanced CT and Standard-Dose I.V. Contrast-Enhanced CT Scans. AJR Am J Roentgenol 2009; 193(1):96-105.
- Omiyale AO, Adjepong S. Histopathological Correlations of Appendectomies: A Clinical Audit of a Single Center. Ann Transl Med 2015; 3(9):119.
- Drake FT, Florence MG, Johnson MG, et al. Progress in the Diagnosis of Appendicitis: A Report from Washington State's Surgical Care and Outcomes Assessment Program. Ann Surg 2012; 256(4):586-94.
- Borushok KF, Jeffrey RB Jr, Laing FC, et al. Sonographic Diagnosis of Perforation in Patients with Acute Appendicitis. AJR Am J Roentgenol 1990; 154(2):275-8.
- 22. Sadot E, Keidar A, Shapiro R, et al. Laparoscopic Accuracy in Prediction of Appendiceal Pathology: Oncologic and Inflammatory Aspects. Am J Surg 2013; 206(5):805-9.